

## Corneal abscesses: Diagnostic and therapeutic difficulties about 180 cases

Salma HASSINA\*, B BEKKAR, Mohammed Amine KRICHENE, Ihssane HASNAOUI, Zahira HAZIL, Loubna ROBBANA, Youness AKKANOUR, Louay SERGHINI, El Hassan ABDALAH

Ophthalmology B, Ibn-Sina University Hospital, Rabat, Morocco.

### Article Info :

Received : 07/06/2024

Revised : 30/06/2024

Accepted: 07/07/2024

Available online: 08/07/2024

DOI: 10.5281/zenodo.12687250

### Corresponding Author:

Salma HASSINA, Ophthalmology B, Ibn-Sina University Hospital, Rabat, Morocco.

### ABSTRACT

Corneal abscesses, whether bacterial, fungal or viral in origin, represent a major public health challenge, and can lead to significant vision loss through corneal scarring or surface irregularities. If left untreated, they can even lead to corneal perforation and endophthalmitis, resulting in permanent ocular damage. Our retrospective, descriptive and analytical study of 180 patients hospitalized for severe corneal abscess revealed risk factors such as ocular trauma, contact lens wear, ocular surgery and underlying medical conditions.

**Keywords:** Abscesses; Corneal; Bacterial; fungal or viral; treatment;

---

## 1. INTRODUCTION

Ocular abscess remains a major cause of blindness worldwide, and represents a difficult public health challenge. Whether fungal, bacterial or viral in origin, it can lead to significant vision loss due to scarring of the cornea or irregularities in its surface. If left untreated, corneal perforation and endophthalmitis can occur, leading to permanent eye damage. Our study will analyze the clinical, microbiological and therapeutic aspects of abscesses.

## 2. MATERIALS AND METHODS

In our series, 180 patients were hospitalized for corneal abscesses during the study period. The sex ratio was 2.21 (69% female / 31% male) and the mean age was 39 years. The average hospital stay was 15 days. The mean duration of consultation was one week. All patients were unilateral. Ocular trauma was the most frequent risk factor in our series, with 100 cases (55.5%); contact lens wear in 40 cases (22%), ocular surgery in 16 cases (9%), the presence of ciliated trichiasis in 4 cases (2%), 9 patients had unbalanced diabetes with a mean hemoglobin of 9% (5%), 5 cases of ocular rosacea (3%) and one case of lagophthalmos (2%). 90% of patients had visual acuity  $\leq 2/10$ . The site was central in 74% of cases, paracentral in 15% and peripheral in 11%. A hypopyon was present in 20% of cases. 20 cases of corneal ulcer were identified using fluorescein. A pre-perforative state was found in 11 cases. Corneal abscess scraping was performed in all patients. The microbiological study was positive in 30 cases, identifying streptococci after culture in 10 cases, staphylococci in 6 cases, Neisseria in 4 cases and suspecting fungal involvement after direct examination in 6 cases, and positive HSV PCR in 4 cases. The majority of patients received empirical broad-spectrum antibiotic therapy with vancomycin and ceftazidime, ciprofloxacin, and hexamidine. Systemic antifungals were indicated in 6 cases, given the lack of improvement with antibiotic therapy and the unavailability of amphotericin B in Morocco. Oral or intravenous antiviral therapy was administered in 4 patients. Progression was favorable in 46% of cases.



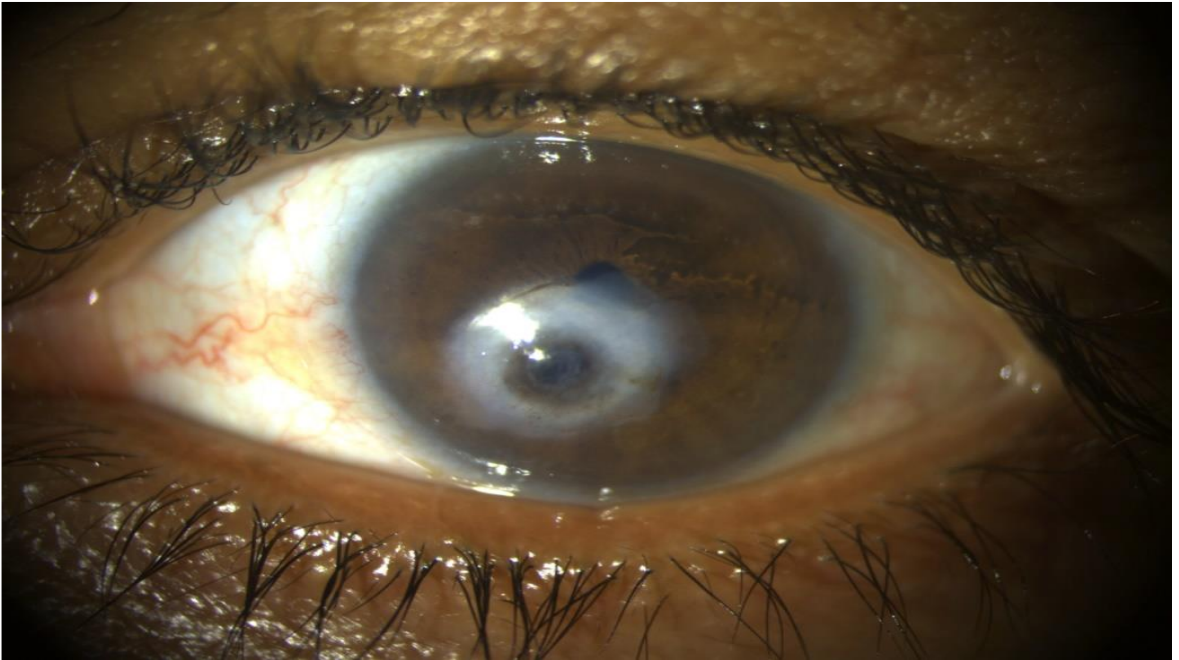

**Figure 1:** Pseudomonas bacterial keratitis in a contact lens wearer with descemetocele



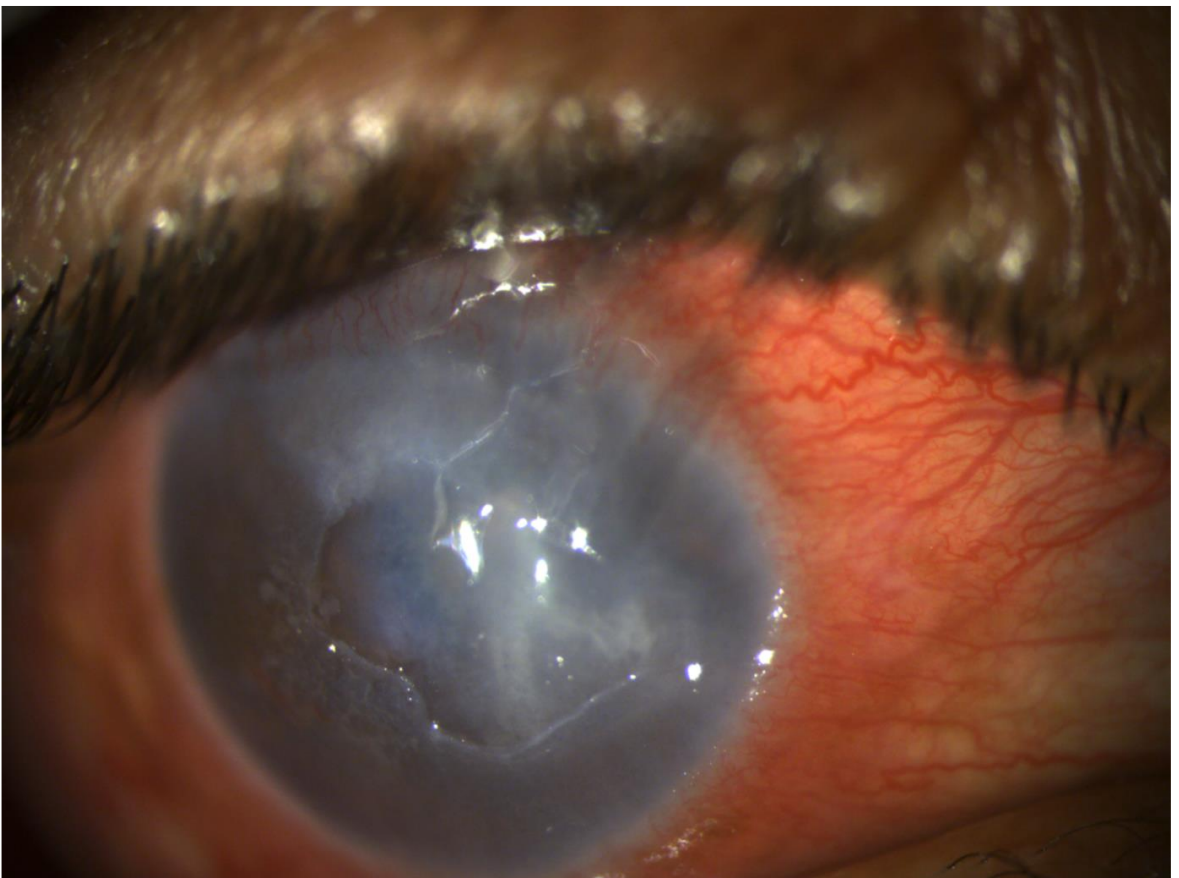

**FIGURE 2:** keratitis with HSV geographic ulcer

### 3. DISCUSSION

Corneal abscesses are serious eye infections that can occur at any age. Elderly people with diabetes or immunodepression, and young patients suffering from eye trauma, are particularly prone. All these risk factors weaken the cornea's defenses, making it vulnerable to bacterial infections, as well as the unsatisfactory quality of samples taken from the cornea or conjunctiva in some cases [1].

Only four groups are identified in 90% of CA [2]: staphylococci, streptococci, *Pseudomonas*, and enterobacteria.

In our study, corneal abscesses affected all age groups, but young adults were the most affected, with a male predominance. This is in line with the literature [3-4]. Individuals suffering from ocular trauma or ocular surface disease are the most frequently affected, as is the case in our situation [5-6].

In our study, we observed a 17% positivity rate for microbiological samples. This result is similar to that of the study carried out by [Seck et al \[7\]](#) in Dakar.

They are mainly due to bacterial, fungal, amoebic, and herpetic infections. The most common bacteria associated with the induction of abscesses are *Pseudomonas aeruginosa*, *Streptococcus pneumoniae*, *Staphylococcus aureus*, Enterobacteriaceae, *Nocardia* sp., Diphtheroids, *Moraxella*, *Serratia* sp [8].

Abscesses are treated according to their clinical severity, as well as ophthalmological and general conditions [9].

The treatment of infectious keratitis of bacterial and fungal origin is based on the use of antibiotics and antifungals such as gentamycin, ciprofloxacin, rifamycin, and amphotericin B [10]. In the 1970s, amoebic keratitis was discovered due to the frequent use of contact lenses. Since then, progress has been made in understanding and treating this pathology [11].

When abscesses are not severe, microbiological diagnosis is generally unnecessary. Patients can be treated at home with commercially available antibiotic eye drops, such as a fluoroquinolone and/or an aminoglycoside [12]. However, in the case of severe abscesses, it is necessary to go to the hospital for broad-spectrum probabilistic antibiotic treatment, using fortified eye drops such as amikacin, ceftazidime, and vancomycin. Before initiating this

---

treatment, a microbiological sample is taken by scraping the cornea. Some authors recommend switching to specific antibiotics once the antibiogram has been established, to reduce the risk of local toxicity. Others, however, suggest a gradual reduction in dosage depending on tolerance and clinical efficacy [13].

To date, no single effective treatment has been described for Acanthamoeba infection, whatever the strain or genotype responsible. Given the small number of reported cases, the pathogenic variability of different strains, and the inherently fluctuating nature of the disease process, it is difficult to establish a universal treatment regimen [14].

Therapy is generally initiated using a biguanide and a diamidine, although there is no clinical evidence to suggest that this is more effective than PHMB monotherapy alone. Drops of PHMB 0.02% and hexamidine are taken daily, day and night, for an initial period of 48 hours, followed by hourly treatment for a further 72 hours during waking hours [15].

Fungal abscesses remain difficult to treat despite the use of topical and systemic antifungal agents and adjuvant surgery, such as corneal transplantation [16].

Treatment of viral corneal abscesses involves a combination of antiviral and anti-inflammatory therapies [17].

If medical treatment fails, surgical approaches such as partial conjunctival flaps may effectively resolve infection and maintain graft clarity. Furthermore, in cases of corneal infiltrates, prolonged anti-inflammatory therapy combining corticosteroids and 0.05% cyclosporine A has shown positive clinical results, leading to improved visual acuity and complete resolution of corneal opacities [18].

#### **4. CONCLUSION**

Corneal abscesses are serious eye infections that can occur across all age groups, with various risk factors. Microbiological samples typically show positivity rates around 17%, with streptococcus being the most frequent bacteria. Treatment varies based on severity, with options including antibiotics, antifungals, and sometimes surgical intervention.

#### **CONFLICTS OF INTEREST**

All authors declare that they have no conflicts of interest.

## REFERENCES

- [1] Khidrou Fadhoullahi Oumarou Sambou, Abdoul Salam Youssoufou Souley, Case series about severe corneal abscesses: Epidemiological, clinical and microbiological study (about 37 cases), *Annals of Medicine and Surgery*, Volume 78, 2022, 103834, ISSN 2049-0801, <https://doi.org/10.1016/j.amsu.2022.103834>.
- [2] Ohtani, Shinichiro, Kimiya Shimizu, Ryohei Nejima, Fumie Kagaya, Makoto Aihara, Takuya Iwasaki, Nobuyuki Shoji, and Kazunori Miyata. 2017. "Conjunctival Bacteria Flora of Glaucoma Patients during Long-Term Administration of Prostaglandin Analog Drops." *Investigative Ophthalmology and Visual Science* 58 (10): 3991–96. doi:10.1167/iovs.1620853.
- [3] Bourcier T, Thomas F, Borderie V, Chaumeil C, Laroche L. Bacterial keratitis: predisposing factors, clinical and microbiological review of 300 cases. *Br J Ophthalmol*. 2003 Jul;87(7):834-8. doi: 10.1136/bjo.87.7.834. PMID: 12812878; PMCID: PMC1771775.
- [4] BOURCIER, T. Abcès de cornée: que faire ou ne pas faire en urgence. *Réalités Ophtalmologiques*, 2012, vol. 191, no 1, p. 1-3.
- [5] J. Caliot, D. Guindolet, A. Ducasse, L. Andreoletti, C. Arndt, Apport diagnostique et thérapeutique des prélèvements microbiologiques des abcès de cornées avec critères de gravité au CHU de Reims entre 2012 et 2014, *Journal Français d'Ophtalmologie*, Volume 40, Issue 1, 2017, Pages 8-16, ISSN 0181-5512, <https://doi.org/10.1016/j.jfo.2016.09.010>.
- [6] Hsin-Yu Liu, Hsiao-Sang Chu, I-Jong Wang, Wei-Li Chen, Fung-Rong Hu, Microbial Keratitis in Taiwan: A 20-Year Update, *American Journal of Ophthalmology*, Volume 205, 2019, Pages 74-81, ISSN 0002-9394, <https://doi.org/10.1016/j.ajo.2019.03.023>.
- [7] R. Limaiem, F. Mghaieth, A. Merdassi, K. Mghaieth, A. Aissaoui, L. El Matri, Les abcès graves de la cornée : à propos de 100 cas, *Journal Français d'Ophtalmologie*, Volume 30, Issue 4, 2007, Pages 374-379, ISSN 0181-5512, [https://doi.org/10.1016/S0181-5512\(07\)89607-0](https://doi.org/10.1016/S0181-5512(07)89607-0).
- [8] Seck SM, Diakhaté M, Oulfath A, Sow MN, Dieng M, Gueye NN. Severe infectious keratitis in tropical environments: 118 cases collected over 10 years. *Med Sante Trop*. 2019 May 1;29(2):151-154. English. doi: 10.1684/mst.2019.0897. PMID: 31379339.
- [9] Lalitha P, Manoharan G, Karpagam R, Prajna NV, Srinivasan M, Mascarenhas J, Das M, Porco TC, Lietman TM, Cevallos V, Keenan JD. Trends in antibiotic resistance in bacterial keratitis isolates from South India. *Br J Ophthalmol*. 2017 Feb;101(2):108-113. doi: 10.1136/bjophthalmol-2016-308487. Epub 2016 Apr 29. PMID: 27130916; PMCID: PMC7325411.
- [10] BOURCIER, T., THOMAS, F., BORDERIE, V., et al. Bacterial keratitis: predisposing factors, clinical and microbiological review of 300 cases. *British Journal of Ophthalmology*, 2003, vol. 87, no 7, p. 834-838.
- [11] JONES, B. R., MCGILL, J. I., et STEELE, A. D. Recurrent suppurative kerato-uveitis with loss of eye due to infection by *Acanthamoeba castellanii*. *Transactions of the ophthalmological societies of the United Kingdom*, 1975, vol. 95, no 2, p. 210-213.
- [12] Dahlgren, Matthew A, Ahila Lingappan, and Kirk R Wilhelmus. 2008. "The Clinical Diagnosis of Microbial Keratitis" 143 (6): 940–44. doi:10.1016/j.ajo.2007.02.030.

- 
- [13] Baum JL, Barza M, Weinstein L. Preferred routes of antibiotic administration in treatment of bacterial ulcers of the cornea. *Int Ophthalmol Clin*. 1973;13(4):31- 7
- [14] Gabison E. Kératites bactériennes : conduite à tenir et antibiothérapie. *Réalités ophtalmologiques*. févr 2013
- [15] LORENZO-MORALES, Jacob, KHAN, Naveed A., et WALOCHNIK, Julia. An update on *Acanthamoeba keratitis*: diagnosis, pathogenesis and treatment. *Parasite*, 2015, vol. 22.
- [16] Butler TK, Males JJ, Robinson LP, Wechsler AW, Sutton GL, Cheng J, Taylor P, McClellan K. Six-year review of *Acanthamoeba keratitis* in New South Wales, Australia: 1997-2002. *Clin Exp Ophthalmol*. 2005 Feb;33(1):41-6. doi: 10.1111/j.1442-9071.2004.00911.x. PMID: 15670077.
- [17] T. Bourcier, A. Sauer, V. Letscher-Bru, E. Candolfi, Kératites fongiques, Volume 1800, Issue 8, 10/2011, Pages 513-596, ISSN 0181-5512, <http://dx.doi.org/10.1016/j.jfo.2011.03.001>
- [18] Emilie Frobert, Sonia Burrel, Sophie Ducastelle-Lepretre, Geneviève Billaud, Florence Ader, Jean Sébastien Casalegno, Viviane Nave, David Boutolleau, Mauricette Michallet, Bruno Lina, Florence Morfin, Resistance of herpes simplex viruses to acyclovir: An update from a ten-year survey in France, *Antiviral Research*, Volume 111, 2014, Pages 36-41, ISSN 0166-3542, <https://doi.org/10.1016/j.antiviral.2014.08.013>.